
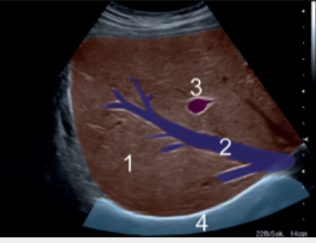

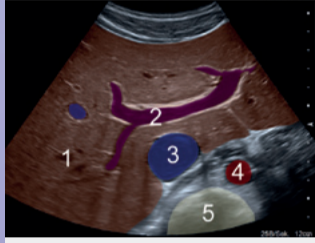
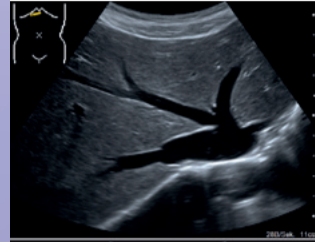
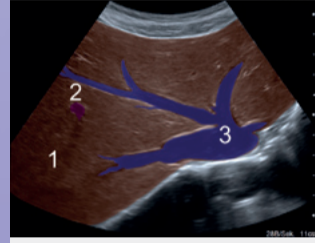

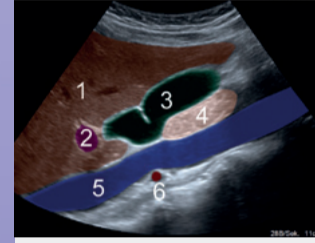

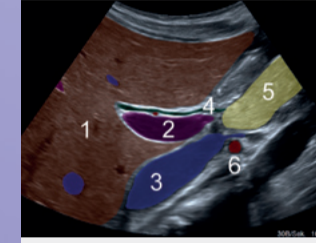
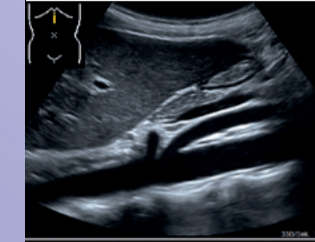
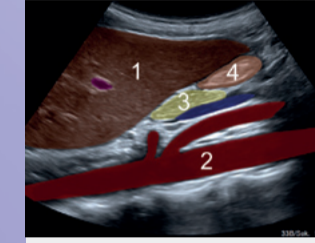





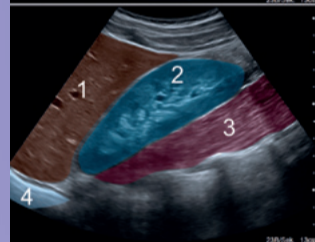

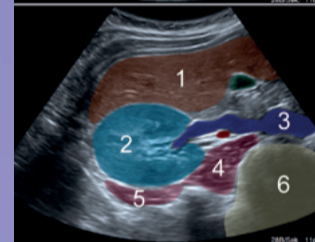

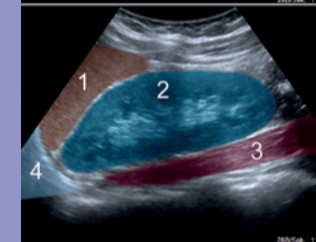

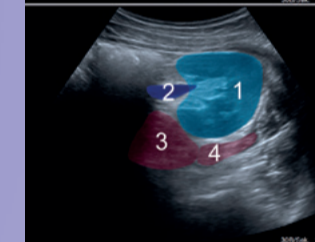

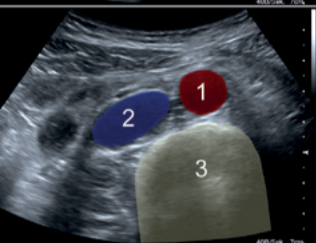
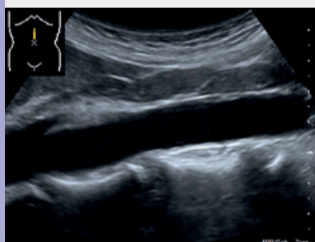
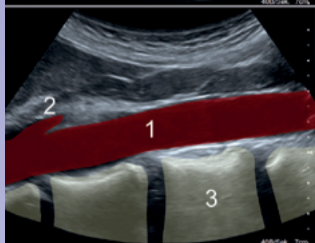

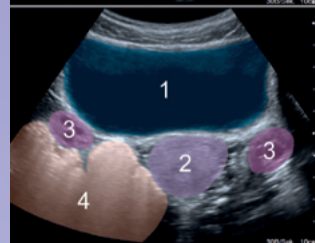
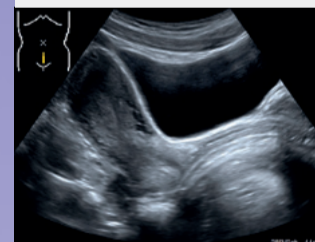
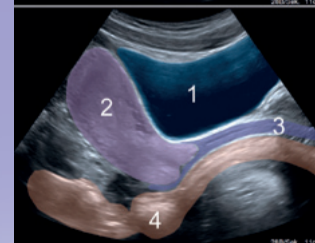

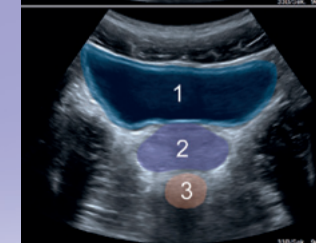
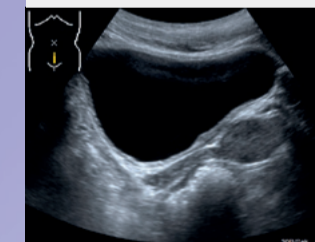
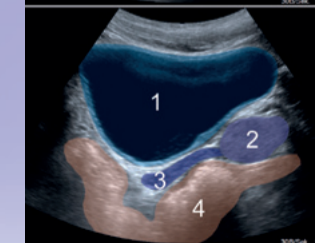


zur Standarddokumentation des Abdomens und kleinen Beckens

<p>Leber quer rechts</p> <p>Standardschnitt 1</p>   <p>1: Leber 2: Lebervene 3: Pfortaderast 4: Lunge</p>	<p>„Springender Hirsch“</p> <p>Standardschnitt 2</p>   <p>1: Leber 2: Pfortader 3: V. cava inf. 4: Aorta 5: Wirbelsäule</p>	<p>„Lebervenenstern“</p> <p>Standardschnitt 3</p>   <p>1: Leber 2: Pfortaderast 3: Lebervenenstern</p>	<p>Gallenblase längs</p> <p>Standardschnitt 4</p>   <p>1: Leber 2: Pfortader 3: Gallenblase 4: Duodenum 5: V. Cava inf. 6: A. renalis dext.</p>	<p>Lig. hepatoduodenale</p> <p>Standardschnitt 5</p>   <p>1: Leber 2: Pfortader 3: V. cava inf. 4: D. choledochus 5: Pankreas 6: A. renalis dext.</p>	<p>Leber links längs mit Aorta</p> <p>Standardschnitt 6</p>   <p>1: Leber 2: Aorta 3: Pankreas 4: Magen</p>
<p>Pankreas</p> <p>Standardschnitt 7</p>   <p>1: Leber 2: Pankreas 3: V. lienalis 4: V. cava inf. 5: Aorta 6: Wirbelsäule</p>	<p>Milz mit Pankreaschwanz</p> <p>Standardschnitt 8</p>   <p>1: Milz 2: Pankreaschwanz 3: V. lienalis</p>	<p>Niere rechts längs</p> <p>Standardschnitt 9</p>   <p>1: Leber 2: Niere 3: M. psoas 4: Lunge</p>	<p>Niere rechts quer</p> <p>Standardschnitt 10</p>   <p>1: Leber 2: Niere 3: V. cava inf. 4: M. psoas 5: M. quad. lumb. 6: Wirbelsäule</p>	<p>Niere links längs</p> <p>Standardschnitt 11</p>   <p>1: Milz 2: Niere 3: M. psoas 4: Lunge</p>	<p>Niere links quer</p> <p>Standardschnitt 12</p>   <p>1: Niere 2: V. renalis sin. 3: M. psoas 4: M. quad. lumb.</p>
<p>Aorta / Cava quer</p> <p>Standardschnitt 13</p>   <p>1: Aorta 2: V. cava inf. 3: Wirbelsäule</p>	<p>Aorta längs</p> <p>Standardschnitt 14</p>   <p>1: Aorta 2: A. mes. sup. 3: Wirbelsäule</p>	<p>Weibliches Becken quer</p> <p>Standardschnitt 15</p>   <p>1: Harnblase 2: Uterus 3: Ovar 4: Darm</p>	<p>Weibliches Becken längs</p> <p>Standardschnitt 16</p>   <p>1: Harnblase 2: Uterus 3: Vagina 4: Rektosigmoid</p>	<p>Männliches Becken quer</p> <p>Standardschnitt 17</p>   <p>1: Harnblase 2: Prostata 3: Rektum</p>	<p>Männliches Becken längs</p> <p>Standardschnitt 18</p>   <p>1: Harnblase 2: Prostata 3: Samenblase 4: Rektosigmoid</p>